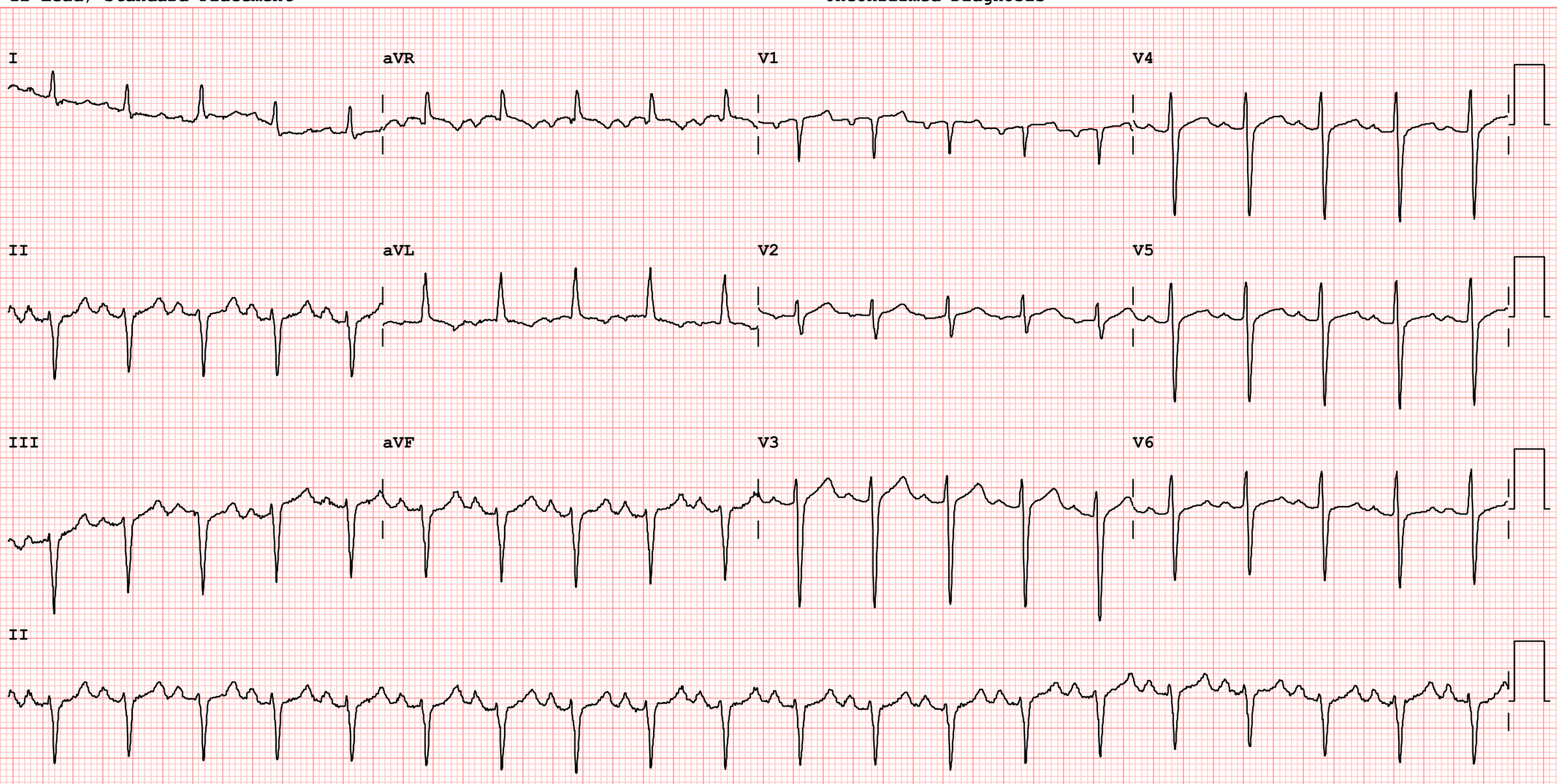
MADIPELLI LAXMINARAYANA 08/05/2022 11:29:58

71 Years Male SRINIVASA HEART CENTRE,HNK,WGL.

Rate	120	. SINUS TACHYCARDIA.....rate> 99
RR	500	. LEFT ANTERIOR FASCICULAR BLOCK.....axis(240,-40), init forces inf
PR	162	. ABNORMAL R-WAVE PROGRESSION, LATE TRANSITION.....QRS area<0 in V5/V6
QRSD	90	. BASELINE WANDER IN LEAD(S) III,aVL
QT	315	
QTcB	445	
QTcF	397	
--AXIS--		
P	70	
QRS	-74	
T	83	

- ABNORMAL ECG -

12 Lead; Standard Placement Unconfirmed Diagnosis



Device: Speed: 25 mm/sec Limb: 10 mm/mV Chest: 10.0 mm/mV F 60~ 0.15-150 Hz 100B CL P?